

# A Methodology for evaluation of Diabetic **Retinopathy from Digital Fundus Images**

Miss D. R. Bhatkar, Dr. D. D. Nawgaje

PG Student, Shri Sant Gajanan Maharaj college of Engineering, Shegaon, India Associate Professor, Shri Sant Gajanan Maharaj college of Engineering, Shegaon, India

Submitted: 15-07-2021	Revised: 29-07-2021	Accepted: 31-07-2021

ABSTRACT: For a particularly long time, automatic diagnosis of diabetic retinopathy from digital fundus images has been an active research topic in the medical image processing community. The research interest is justified by the excessive potential for new products in the medical industry and possible reductions in healthcare costs. However, the maturity of state-of-the-art algorithms cannot be judged due to the lack of commonly accepted and representative image database with a verified ground truth and strict evaluation protocol. In this study, problems and issues related to the database are discussed from medical, image processing, and security perspectives. Based on the discussion, an evaluation methodology is proposed and a prototype image database with the ground truth is described. The database is made publicly available for benchmarking diagnosis algorithms. By utilizing the proposed database, it is now possible compare different algorithms, and correspondingly, analyze their maturity for technology transfer from the research laboratories to the medical practice.

# I. INTRODUCTION

Diabetes has become one of the rapidly increasing health threats worldwide [19]. Only in Finland there are 30 000 people diagnosed to the type 1 maturity onset diabetes in the young, and 200 000 people diagnosed to the type 2 latent autoimmune diabetes in adults [1]. In addition, the current estimate predicts that there are 200 000 undiagnosed patients [1]. Proper and early treatment of diabetes is cost effective since implications of poor or late treatment are very expensive. In Finland, only 10% of the total health care costs of diabetes arise from 70% of early diagnosed patients while the remaining 90% arise from the patients having poor treatment (30%) [2]. This fact promotes the study of automatic diagnosis methods for screening over larger populations. Fundus imaging has an important role in diabetes monitoring since occurrences of retinal

abnormalities are common and consequences serious. However, since the eye fundus seems to be sensitive to vascular diseases, fundus imaging is considered as a candidate for non-invasive screening of diabetes. The success rate of screening depends on accurate fundus image capturing and especially on accurate and reliable image algorithms for detecting processing the abnormalities. Various algorithms have been proposed by many research groups for this purpose. However, it is impossible to judge the accuracy and reliability of the approaches because of the lack of commonly accepted and representative fundus image database and evaluation protocol. The commonly accepted protocol could evaluate the maturity of state-of-the-art methods, i.e., produce the achieved sensitivity and selectivity rates. This would finally allow the technology transfer from research laboratories to practice.

The main contribution of this work is a framework for evaluating methods for an automatic diabetic retinopathy diagnosis. A prototype database with the ground truth and evaluation protocol are proposed. Experimental results for a method from the literature are reported. This study provides the means for the trustable evaluation of automatic diabetic retinopathy. The idea for this approach originates from the strict regulations for the valuation of biometric authentication method, e.g., the FERET protocol for face recognition methods [13].

# A. Diabetic retinopathy

In the type 1 diabetes, the insulin production is permanently damaged, whereas in the type 2 diabetes, the person is suffering from increased resistance to insulin. The type 2 diabetes is a familial disease, but also related to limited physical activity and lifestyle [19]. The diabetes may cause abnormalities in the retina (diabetic retinopathy), kidneys (diabetic nephropathy), and nervous system (diabetic neuropathy) [11]. The diabetes is also a major risk factor in cardiovascular



diseases [11]. The diabetic retinopathy is a complication of diabetes, causing abnormalities in the retina, and in the worst case, blindness. Typically, there are no salient symptoms in the early stages of diabetes, but the number and severity predominantly increase during the time. The diabetic retinopathy typically begins as small changes in the retinal capillary. The first detectable abnormalities are microaneurysms (Fig. 1(a)) which are local distensions of the retinal capillary and which cause intra-retinal haemorrhage (Fig. 1(b)) when ruptured [6]. In time, the retinal edema and hard exudates (Fig. 1(c)) are followed by the increased permeability of the capillary walls [6]. The hard exudates are lipid formations leaking from these weakened blood vessels. This state of the retinopathy is called non-proliferative diabetic retinopathy. However, if the above- mentioned abnormalities appear in the central vision area (macula), it is called diabetic maculopathy [18]. As the retinopathy advances, the blood vessels become obstructed which causes microinfarcts in the retina. These microinfarcts are called soft exudates

(Fig. 1(d)). When a significant number of soft exudates (> 6), or intraretinal microvascular abnormalities are encountered, the state of the retinopathy is defined as preproliferative diabetic retinopathy. The preproliferative diabetic retinopathy can quickly turn into proliferative diabetic retinopathy when extensive lack of oxygen causes the development of new fragile vessels. This is called as neovascularization (Fig. 1(e)) which is a serious state threatening eye sight. The field of eye sight can be obstructed by a haemorrhage to the vitreous body which is a common cause of blindness for the type 1 diabetes. The neovascularization can tear retina, and when it is located near the center of macula, it can cause the loss of eye sight [18]. Due to the progressive nature of the retinopathy, regular monitoring is needed after diagnosis. However, broad screenings cannot be performed due to the fact that the fundus image examination requires attention of medical experts. For the screening, automatic image processing methods must be developed.



Figure 1: Abnormal findings in the eye fundus caused by the diabetic retinopathy: (a) microaneurysms (marked with an arrow), (b) haemorrhages, (c) hard exudates, (d) soft exudate (marked with an arrow), and (e) neovascularization.

#### **B.** Automatic methods

As mentioned previously, the diagnosis of diabetic retinopathy can be divided into the following two categories:

- 1. Screening of the diabetic retinopathy
- 2. Monitoring of the diabetic retinopathy

Most automatic systems approach the detection directly using shape, color, and domain knowledge of diabetic retinopathy findings, but the abnormalities can also be found in- directly by detecting changes between two fundus images taken from the same eye in different time moment [8, 14]. The direct approach contributes to screening of the disease, where indirect approach contributes to both screening and monitoring of the diabetic retinopathy. Both approaches use roughly the following stages for finding abnormalities in fundus images: 1) image enhancement 2) candidate diabetic retinopathy finding detection 3) classification to correct diabetic retinopathy category (or hypothesis rejection). Some of the

main features distinguishing between the different findings and normal fundus parts are the color and brightness. The same features have been verified also by ophthalmologists. Unsurprisingly these features dominate in the automatic methods, and therefore will be shortly reviewed in our brief surveys for different type of findings in Section 2.1.1 and Section 2.1.2. Most of the automatic methods also detect normal fundus parts, such as optic disk, blood vessels, and macula. The automatic methods either use the vital domain information provided by the normal fundus parts or remove them due to their similar color and shape appearance with abnormal fundus findings. The detection of normal fundus parts is not considered in this study.

#### II. LITERATURE SURVEY A. Image enhancement methods

Niemeijer et al. [10] estimated nonuniform background intensity of fundus image by



applying median filtering to the green channel of the fundus image. Shade correction was generated by subtracting the result from the original green channel.

Fleming et al. [3] had similar approach for microaneurysms, but the green channel of the original fundus image was divided with the background intensity image. In addition, the shade corrected image was normalized for global image contrast by dividing with its standard deviation. Multiple local contrast enhancement methods were tested to improve detection accuracy.

In hemorrhage detection, Zhang and Chutape [22] used histogram specification applied to each individual RGB color component to normalize the colors between different fundus images.

Sinthayothin et al. [16] used local contrast enhancement to equalize the intensity variation in fundus images. The fundus images were transformed from RGB color model to IHS color model and the local contrast enhancement was applied to the intensity component of the image.

Detection and classification methods: Niemeijer et al. [10] extracted the candidate finding areas by assigning posterior probability of being red finding for every pixel us- ing Gaussian filter and its derivates as features for k-nearest neighbor clustering. Shape and intensity properties of the candidate areas were used for more accurate abnormal red finding and normal red finding classification.

Fleming et al. [3] segmented candidate microaneurysm areas by applying region growing to image enhanced with morphological top-hat operation and thresholding. The result candidate areas were classified with k-nearest neighbor clustering using the shape and intensity information.

Zhang and Chutape [22,23] used hemorrhage areas restricted by finite window in training images as input for support vector machine. To detect different sized hemorrhages a pyramid of images was generated by changing the resolution of fundus image. The local minima of the support vector machine provided evidence map were selected as hemorrhage locations. The principal component analysis was used to reduce the complexity of feature space.

Sinthanayothin et al. [16] sharpened the edges of red finding regions by applying moat operator to green channel of the contrast enhanced image. From the result image, red findings were extracted with recursive region growing and thresholding.

#### **B. Hard and soft exudates**

Image enhancement methods: Narasimhaiyer et al. [8] used normal retinal findings (vasculature, optic disk, fovea, and abnormal findings) to estimate the illumination component using iterative robust homographic surface fitting to compensate the non- uniform illumination in fundus images.

In detection of bright diabetic retinopathy areas from fundus images, Zhang and Chutape [24] applied adaptive local contrast enhancement to subimage areas using the local mean

and standard deviation of intensities. The same approach was used by Osareh et al. [12] after color normalization between fundus images using histogram specification.

Wang et al. [21] adjusted the image brightness using brightness transform function similar to gamma correction.

Detection and classification methods: Hsu et al. [4] determined abnormal and normal finding areas using intensity properties for dynamic clustering. From the result abnormal areas, hard exudates were separated from soft exudates and drusen using intensity contrast information between abnormal areas and immediate background. The domain knowledge of retinal blood vessels were used to remove false artifacts.

Walter et al. [20] eliminated the vessels by applying morphological closing to the luminance component of the fundus image. From the result, within a sliding window local standard variation image was calculated and thresholder into coarse exudate areas. More accurate contours were acquired by thresholding difference between original image and morphologically reconstructed image.

Sa`nchez et al. [15] used yellowish color and sharp edges to distinguish hard exudates from the fundus images. The image pixels were classified into background and yellowish objects using minimum distance discrimination, where the count our pixels of extracted optic disk were used as background color reference and pixels inside the con- tour were used as yellowish object color reference. The segmented yellowish areas and

their edge information extracted with Kirsch's mask were combined to hard exudates areas using boolean operator.

Zhang and Chutape [24] located the bright abnormal regions in fundus images by applying fuzzy c-means clustering in LUV color space. The result areas were classified to hard exudates, soft exudates, and normal findings using support vector machine.

Osareh et al. [12] searched the coarse hard



exudate areas using fuzzy c-means cluster- ing with Gaussian smoothed histograms of each color band of the fundus image. The segmented areas were classified to exudate and non-exudate regions using neural net- works. Color, region size, mean and standard deviation of intensity, and edge strength were used as features.

Li and Chutape [7] segmented exudates with combination of Canny edge detection and region growing in LUV color space. Gradient, mean pixel value, and seed pixel value were used as criteria in region growing.

Niemeijer et al. [9] used a similar approach for bright abnormal region detection as they used for finding abnormal red regions in [10]. In addition to the previous work, the prior knowledge of optic disk and vascular arch were used to improve detection accuracy.

Sinthanayothin et al. [16] clustered similar pixels using intensity difference as criteria for recursive region growing. The region with the most pixels were considered as background and defined the threshold value for hard exudate areas.

Wang et al. [21] used spherical color coordinates as features for the classification of fundus image pixels to background and bright abnormal findings using minimum dis- tance discriminant. The abnormal findings were verified using local-window-based method.

# **III. EVALUATION DATABASE**

A necessary tool for the reliable evaluation and comparison of medical image processing algorithms is a database including a selected set of high-quality medical images which are representatives of the diabetic retinopathy and have been verified by experts. In addition to the images, also information about the medical findings must be avail- able. This information of findings is called the ground truth. An accurate algorithm should take an image as input, and output a result or description which is consistent with the ground truth. In the evaluation, the consistency is measured and compared between the algorithms. In the following, we describe images and ground truth for DIARETDB0.

#### A. Fundus images

The current database consists of 130 color fundus images of which 20 are normal and 110 contain signs of the diabetic retinopathy. The images were taken in the Kuopio university hospital. The images were dedicatedly selected, but their distribution does not correspond to any typical population, i.e., the data is biased - no a priori information can be devised from it. Images were captured with few 50 degree field- of-view digital fundus cameras with unknown camera settings (flash intensity, shutter speed, aperture, gain) (Fig. 2). The images contain an unknown amount of imaging noise and optical aberrations (dispersion, transverse and lateral chromatic, spherical, field curvature, coma, astigmatism, distortion), and unknown accuracy of photometric information (color or intensity). Variance over the visual appearance of different retinopathy findings can, thus, be considered as maximal. However, The data correspond to practical situations, and can be used to evaluate the general performance of diagnosis methods. The general performance corresponds to the situation where no calibration is performed (no correspondence to the real-world measurements), but where images correspond to commonly used imaging conditions, i.e., the conditions typically encountered in hospitals. This data set is referred to as "calibration level 0 fundus images".

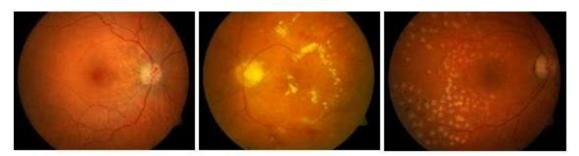

(a) (b) (c) Figure 2: Fundus images: (a) normal fundus, (b) abnormal fundus, and (c) abnormal fundus after treatment by photo-coagulation.

#### **B.** Ground truth

The most important accuracy measures for medical diagnosis methods are sensitivity and

specificity. Sensitivity and specificity are defined on the image basis – an image either contains a specific finding or not despite the fact that the



diabetic retinopathy findings do have spatial locations in the fundus. For the computer vision researchers, it is important to ensure that the automatically extracted diabetic retinopathy findings also spatially correspond the findings marked by experts, that is, they appear at the same location in the image. Thus, the more detailed expert ground truth contains also the description of visual appearance of diabetic retinopathy findings. For every fundus image there is a corresponding ground truth file. A ground truth file contains all finding types found in the specific image file. An example ground truth file contains e.g.: red small dots hemorrhage hard exudates soft exudates neovascularization

If a certain finding type is not found in the image, it is marked as not available (n/a):

Red small dots hemorrhage hard exudates  $n/a \ neovascularization$ 

#### C. Marking visual findings

The image ground truth is based on expert-selected findings related to the diabetic retinopathy and normal fundus structures (see Fig. 3). A person with a medical education (M.D.) and specialization to ophthalmology is considered as an expert.

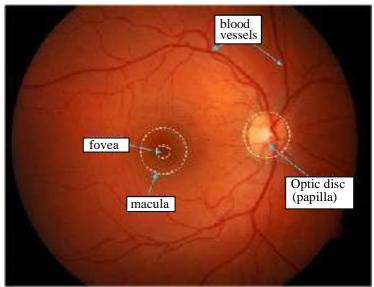

Figure 3: Structural elements of a normal fundus.

A special software tool was provided for the experts to inspect the fundus images and annotate the findings. The user interface of the current software version is shown in Fig. 4. It should be noted that the workstation displays were not calibrated. Therefore, the diabetic retinopathy findings were not equally visible on all displays. However, the situation corresponds to the current best practices. The ground truth tool provided two graphical marking directives at the time of marking and the usage was not instructed for the medical experts. This freedom of choice was allowed to prevent a biased scheme, and the medical experts were allowed construct their own best practices to mark different findings. It was possible to use different combinations of the graphical directives for the same type of findings. Currently, The following graphical directives are:



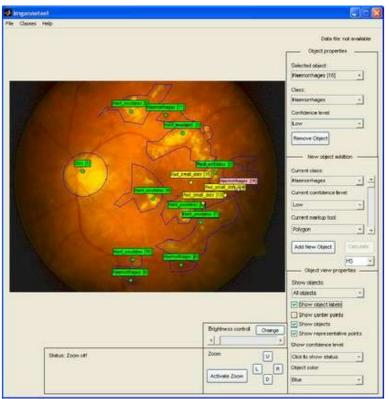

Figure 4: Graphical tool for gathering knowledge from medical experts.

- 1. Centroid (Fig. 5(a)),
- 2. Polygon region (Fig. 5(b)),
- 3. Circle region (Fig. 5(c)),
- 4. Ellipse region (Fig. 5(c)), and
- 5. Representative point (Fig. 5(e)).

In addition to the graphical directives, the

image annotation tool provided a gamma correction tool and semi-automatic tool for more accurate definition of the finding areas (Fig. 5(e)). The semiautomatic tool used the color information provided by the representative point. In gathering the expert knowledge, the semi-automatic tool was not used.

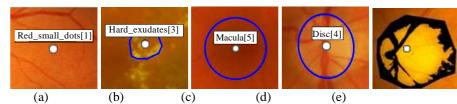

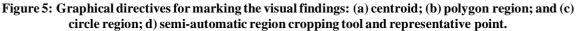

#### **D.** Training and test sets

The set of 130 images was divided into 5 image categories, and a fixed number of randomly selected images were taken from each category to form the training set. The rest of the images compose the test set. The image categories were formed to confirm that each diabetic retinopathy finding type is included in the both training and test sets. The diabetic retinopathy finding types that each image group contains are the following:

1. Red Small dots, haemorrhages, hard exudates.

- 2. Red Small dots, haemorrhages, hard exudates, softexudates.
- 3. Red Small dots, haemorrhages, hard exudates, soft exudates, neovascularization.
- 4. Red small dots, haemorrhages, soft exudates, neovascularization.
- 5. Normal.



International Journal of Advances in Engineering and Management (IJAEM) Volume 3, Issue 7 July 2021, pp: 3348-3355 www.ijaem.net ISSN: 2395-5252

### IV. CONCLUSION AND FUTURE RESEARCH

The development of image processing methods to a mature level where the results can be transferred from the research laboratories to practice requires the following: accepted and applied protocols for evaluating the methods, protocols that are similar to the strict regulations in the medical treatment, and medicine research. Medical image processing is not different from the medical practice in that sense. We proposed the first step for a standardized evaluation of methods for detecting find- ings of diabetic retinopathy. DIARETDB0 is in many ways a difficult database, but it corresponds to the situation in practice: the images are uncalibrated, expert evaluation is free form and the displays used to view the images are uncalibrated. In the future, however, we will continue to develop the database and evaluation methodology. The following development steps will be taken:

- 1. The fundus camera and optics are calibrated due to deficiencies of imaging (as the results, optical distortions are known and photometric information is the same between images). Calibration level 1 achieved.
- 2. A predefined set of directives for different kinds of findings is provided to the experts. The directives prevent the free form description, and thus, allow control over subjective interpretations.
- Findings are classified based on the confidence level (high, medium, low) given by the expert. All findings are independently verified by several experts.
- 4. The effect of display calibration for the experts will be valuated.
- 5. Sensitivity and specificity measures will be improved (sensitivity/specificity function).
- 6. Location of normal findings will be added to the data and a protocol for evaluating also their localization accuracy

# REFERENCES

- [1] Finnish Diabetes Association. Development programme for the prevention and care of diabetes, 2001. ISBN 952 5301-13-3.
- [2] Finnish Diabetes Association. Programme for the prevention of type 2 diabetes in Finland, 2003. ISBN 952-5301-36-2.
- [3] Alan D. Fleming, Sam Philip, Keith A. Goatman, John A. Olson, and Peter F. Sharp. Automated microaneurysm detection using local contrast normalization and local vessel detection. IEEE Transactions in Medical Imaging, 25(9):1223–1232, September

2006.

- [4] Wynne Hsu, P. M. D. S Pallawa, M. Li Lee, and Au Eong K.-G. The role of domain knowledge in the detection of retinal hard exudates. In Proc. of the IEEE Conference on Computer Vision and Pattern Recognition (CVPR), volume 2, pages 246– 251, Kauai, Hi, USA, December 2001.
- [5] M. Kuivalainen. Retinal image analysis using machine vision. Master's thesis, Lappeenranta University of technology, 2005, Finland.
- [6] L. Laatikainen. Diabeettinen retinopatia, kuvasto silm a"npohjalo"ydo"sten tutkintaan. Finnish Diabetes Association, 2002. ISBN 952-5301-28-1.
- [7] Huiqi Li and Opas Chutape. Automated feature extraction in color retinal im- ages by a model-based approach. IEEE Transactions on Biomedical Engineering, 51(2):246–254, February 2004.
- [8] Harihar Narasimha-Iyer, Ali Can, Bandrinath Roysam, Charles V. Stewart, Howard L.Tanenbau, Anna Majerovics, and Hanumant Singh. Robust detection and classfication of longitudinal changes in color retinal fundus images for monitoring diabetic retinopathy. IEEE Transactions on Biomedical Engineering, 53(6):1084–1098, June 2006.
- [9] M. Niemeijer, M. D Abra`moff, and B. van Ginneken. Automatic detection of the presence of bright lesions in color fundus photographs. In Proceedings of IFMBE the 3rd European Medical and Biological Engineering Conference, volume 11 of 1, pages 1823–2839, Prague and Czech Republic, November 2005.
- [10] M. Niemeijer, B. van Ginneken, J. Staal, M. S. A. Suttorp-Schulten, and N. D. Abramoff. Automatic detection of red lesion in digital color fundus photographs. IEEE Transactions on Medical Imaging, 24(5):584–592, May 2005.
- [11] M. Niemi and K. Winell. Diabetes in Finland, prevalence and variation in quality of care. Kirjapaino Hermes Oy, Tampre, Finland, 2006.
- [12] Alireza Osareh, Majid Mirmehdi, Barry Thomas, and Richard Markham. Classification and localization of diabeticrelated eye disease. In Proc. of 7th European Conference on Computer Vision (ECCV), pages 502–516, 2002.
- [13] P.J. Phillips, H. Moon, S.A. Rizvi, and P.J. Rauss. The FERET evaluation method-

DOI: 10.35629/5252-030733483355 Impact Factor value 7.429 | ISO 9001: 2008 Certified Journal Page 3354



ology for face-recognition algorithms. IEEE Trans. on Pattern Analysis and Ma- chine Intelligence, 22(10), 2000.

- [14] Richard J. Radke, Srinivas Andra, Omar Al-Kofahi, and Badrinath Roysam. Im- age change detection algorithms: a systematic survey. IEEE Transactions on Image Processing, 14(3):294–307, March 2005.
- [15] C. I. Sa'nchez, R. Hornero, M. I. Lo'pez, and J. Poza. Retinal image analysis to detect and quantify lesions associated with diabetic retinopathy. In Proceedings of the 26th Annual International Conference of the IEEE Engineering in Medicine and Biology Society (EMBS), pages 1624–1627, San Francisco, CA, USA, September 2004.
- [16] C. Sinthayothin, J. F. Boyce, T. H. Williamson, E. Mensah, S. Lal, and D. Usher. Automated detection of diabetic retinopathy on digital fundus images. Diabetic Medicine, 19:105–112, 2002.
- [17] P. Summanen, V. Kallioniemi, J. Komulainen, H. Lamminen, H. Leva"nen, E. Orhanen, S. Tulokas, T. Virtamo, and G. von Wendt. Diabeettinen retinopatia. Duodecimo, 11:1387–1400, 2006.
- [18] Suomen deacetylation retinopatia ryhma". Diabeettinen retinopatia seuranta, hoito ja na"ko"vammautuneen diabetic kuntoutus. Diabetes-lehden l a" a"ka"riliite, 1992.
- [19] Gunvor von Wendt. Screening for diabetic retinopathy: Aspects of photographic methods. PhD thesis, Karolinska Institute, 2005.
- [20] T. Walter, J.-C. Klein, P. Massin, and A. Erginay. A contribution of image processing to the diagnosis of diabetic retinopathy detection of exudates in color fundus images of the human retina. IEEE Transactions on Medical Imaging, 21:1236–1243, October 2002.
- [21] Huan Wang, Wynne Hsu, Kheng Guan Goh, and Mong Li Lee. An effective approach to detect lesions in color retinal images. In Proc. of the IEEE Conf. on Computer Vision and Pattern Recognition (CVPR), pages 181–186, 2000.
- [22] Xiaohoui Zhang and Opas Chutape. A SVM approach for detection of hemorrhages in background diabetic retinopathy. In Proceedings of International Joint Conference on Neural Networks, pages 2435–2440, Montreal and Canada, July 2005.
- [23] Xiaohoui Zhang and Opas Chutape. Topdown and bottom-up strategies in lesion

detection of background diabetic retinopathy. In Proc. of the IEEE Conf. on Computer Vision and Pattern Recognition (CVPR), volume 2, pages 422–428, San diego, CA, USA, July 2005.

[24] Xiaohui Zhang and O. Chutatape. Detection and classification of bright lesions in colour fundus images. In Proceedings of IEEE International Conference on Image Processing (ICIP), volume pages 139–142, October 2004.

DOI: 10.35629/5252-030733483355 Impact Factor value 7.429 | ISO 9001: 2008 Certified Journal Page 3355